KATTA LAKSHMI

11/11/2022 13:21:46

65 Years

Female

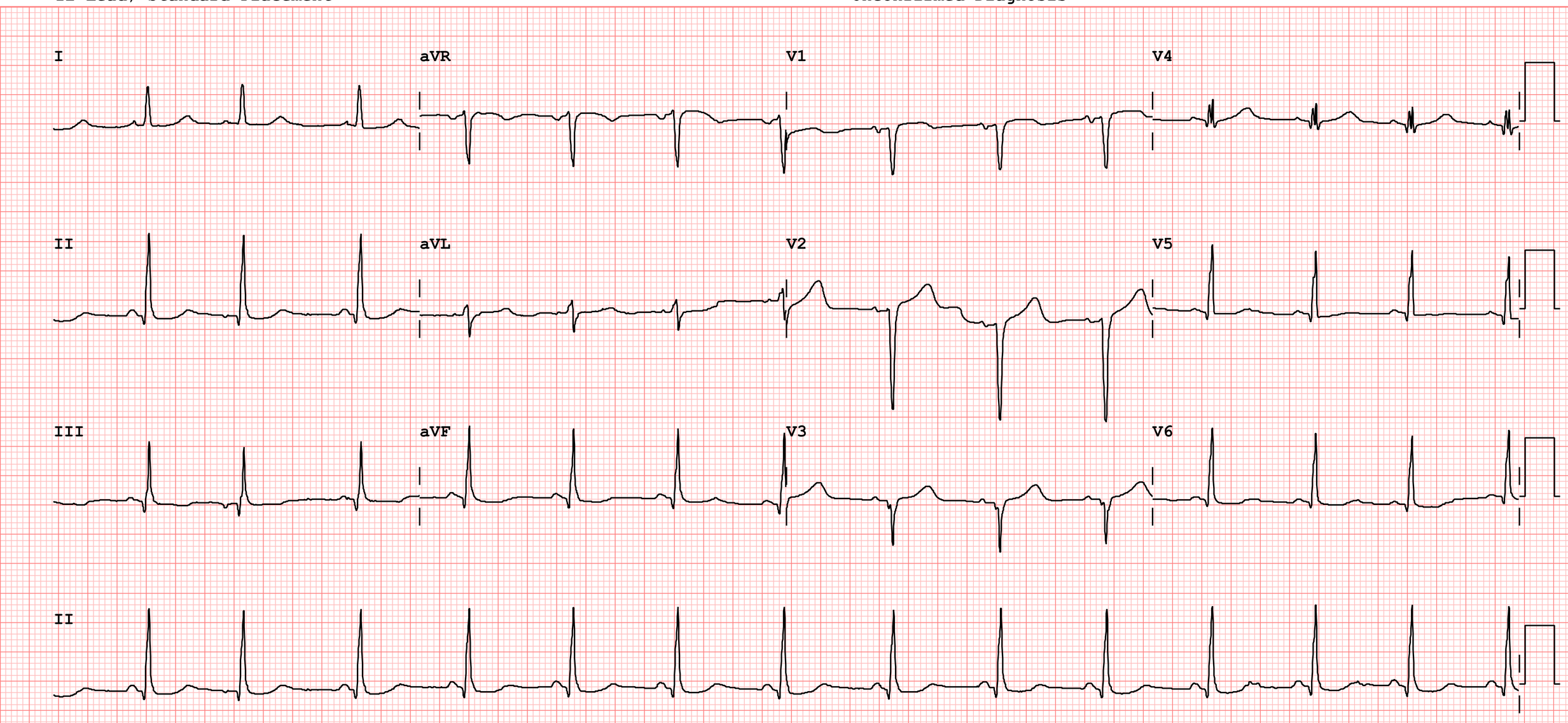
SRINIVASA HEART CENTRE,HNK,WGL.

Rate	84	. SINUS RHYTHM	normal P axis, V-rate 50- 99
RR	714	. BORDERLINE SHORT PR INTERVAL	PR int <120mS
PR	112	. PROBABLE ANTEROSEPTAL INFARCT, RECENT	Q, ST>0.15mV, T neg, V1-V2
QRSD	87		
QT	377		
QTcB	446		
QTcF	422		
--AXIS--			
P	59		
QRS	58		
T	11		

- ABNORMAL ECG -

12 Lead; Standard Placement

Unconfirmed Diagnosis



Device:

Speed: 25 mm/sec

Limb: 10 mm/mV

Chest: 10.0 mm/mV

F 60~ 0.15-150 Hz

100B CL

P?